

Nevus with melanoma



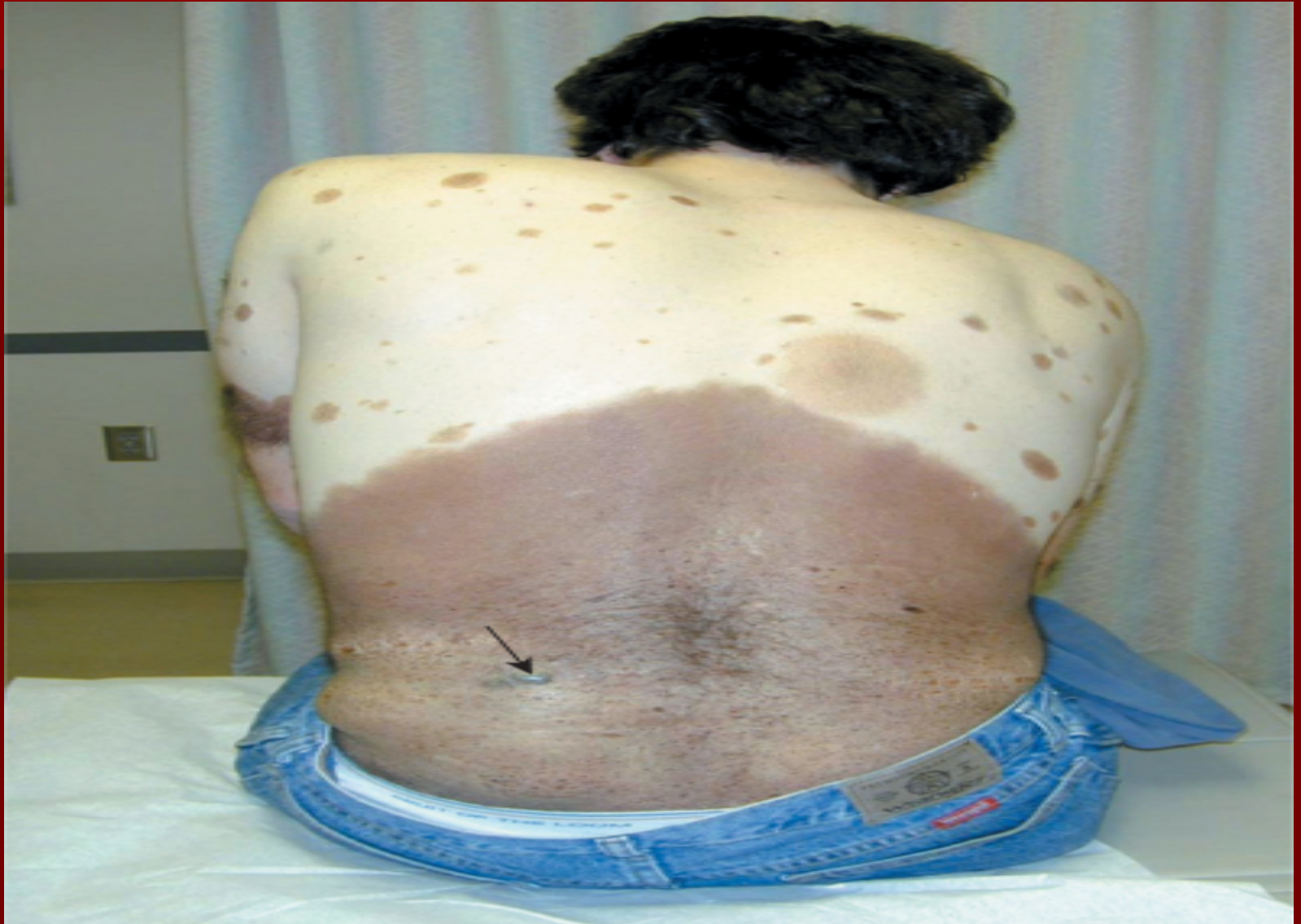

Lentigo maligna melanoma



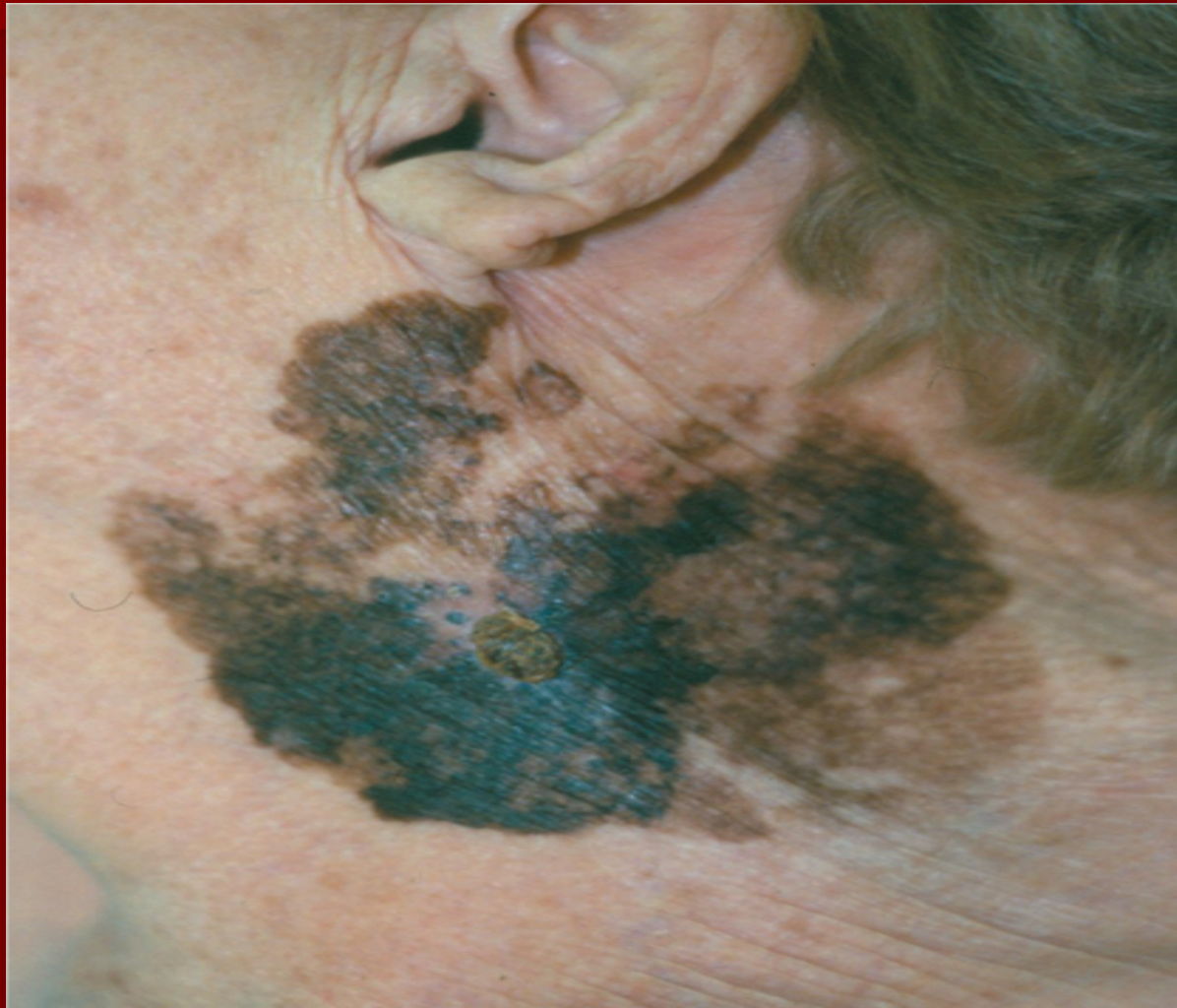

Superficial spreading melanoma



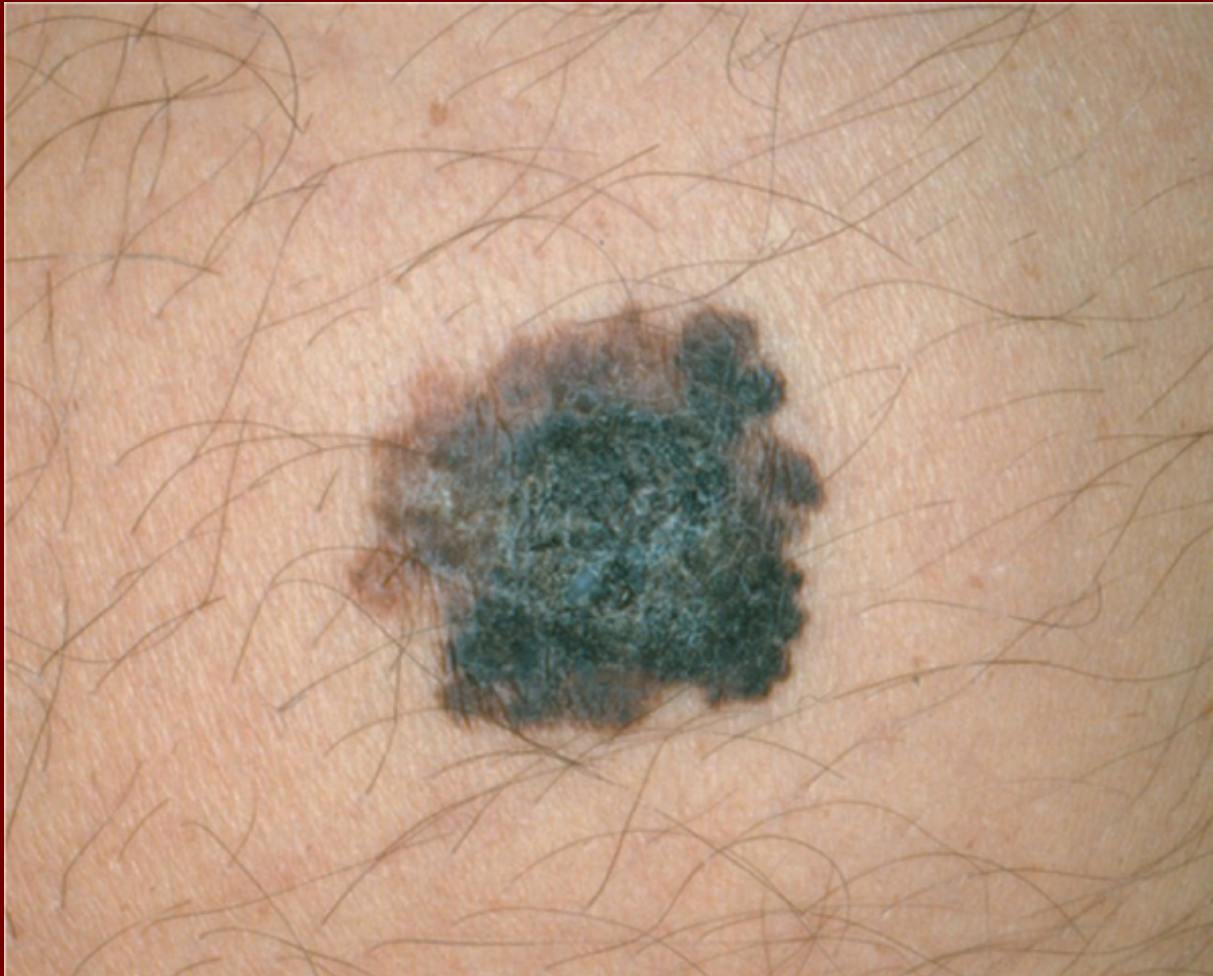

Acral lentiginous melanoma



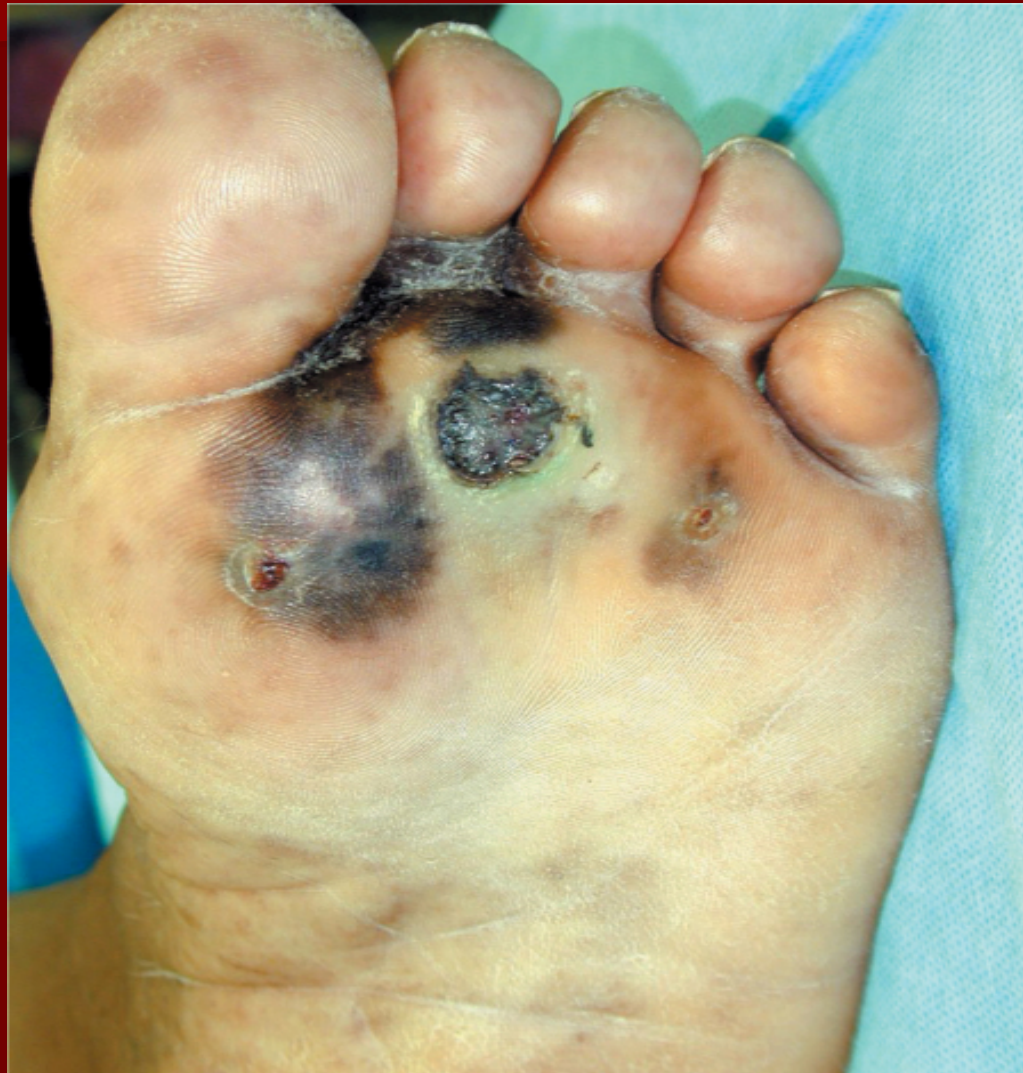

Nodular melanoma



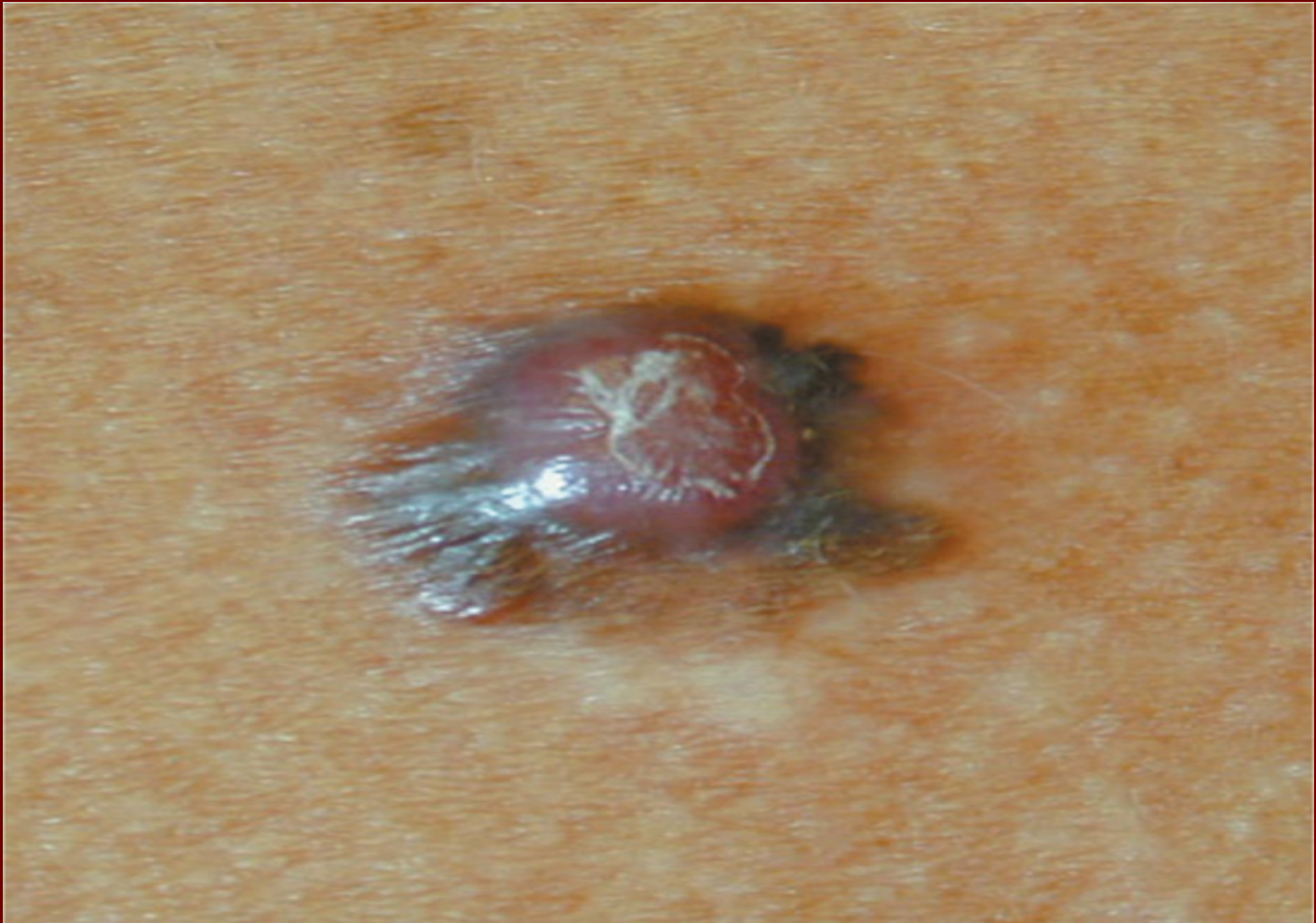

Local recurrences



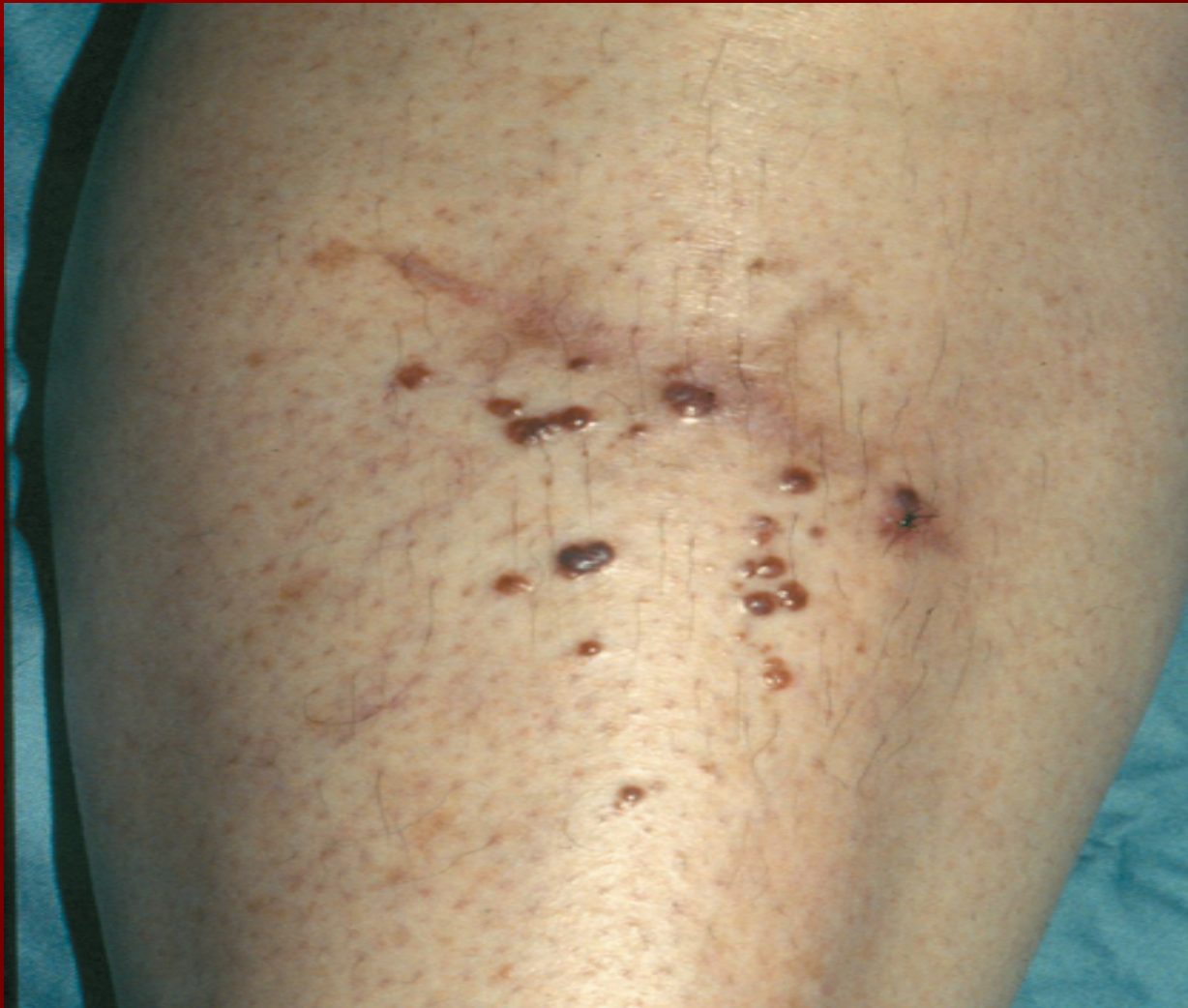

Squamous cell in transplant pt



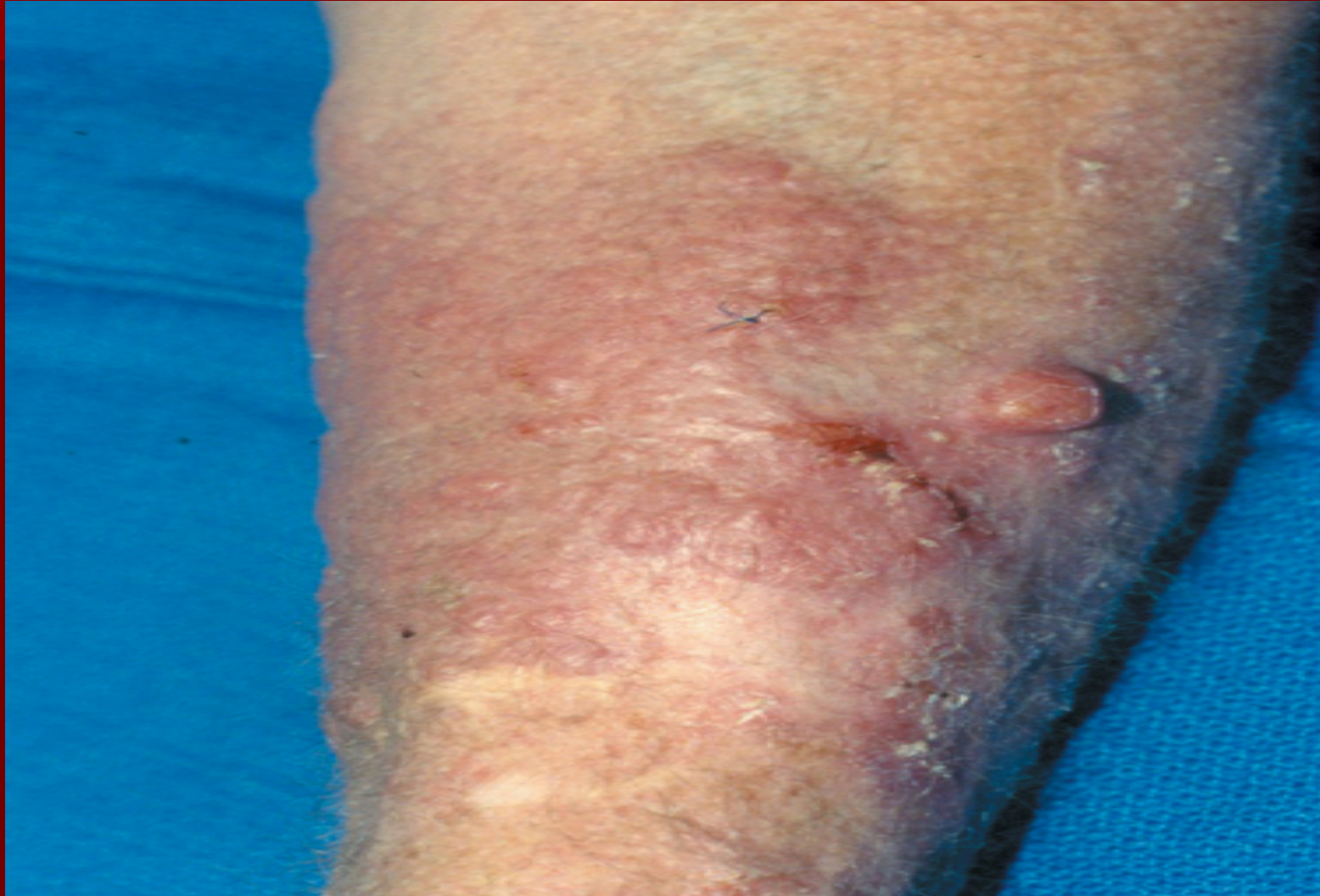

Squamous cell



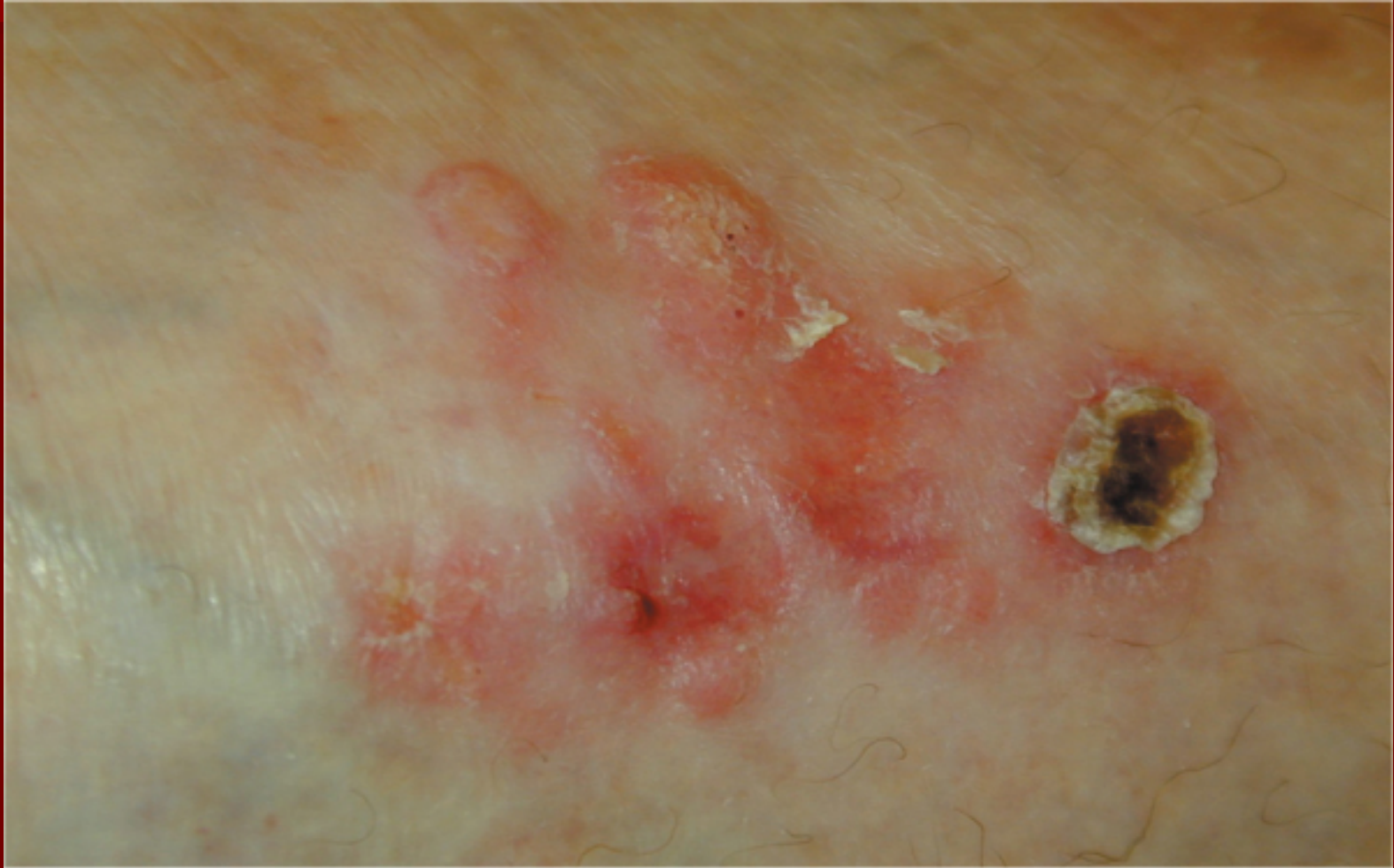

Marjolin's ulcer

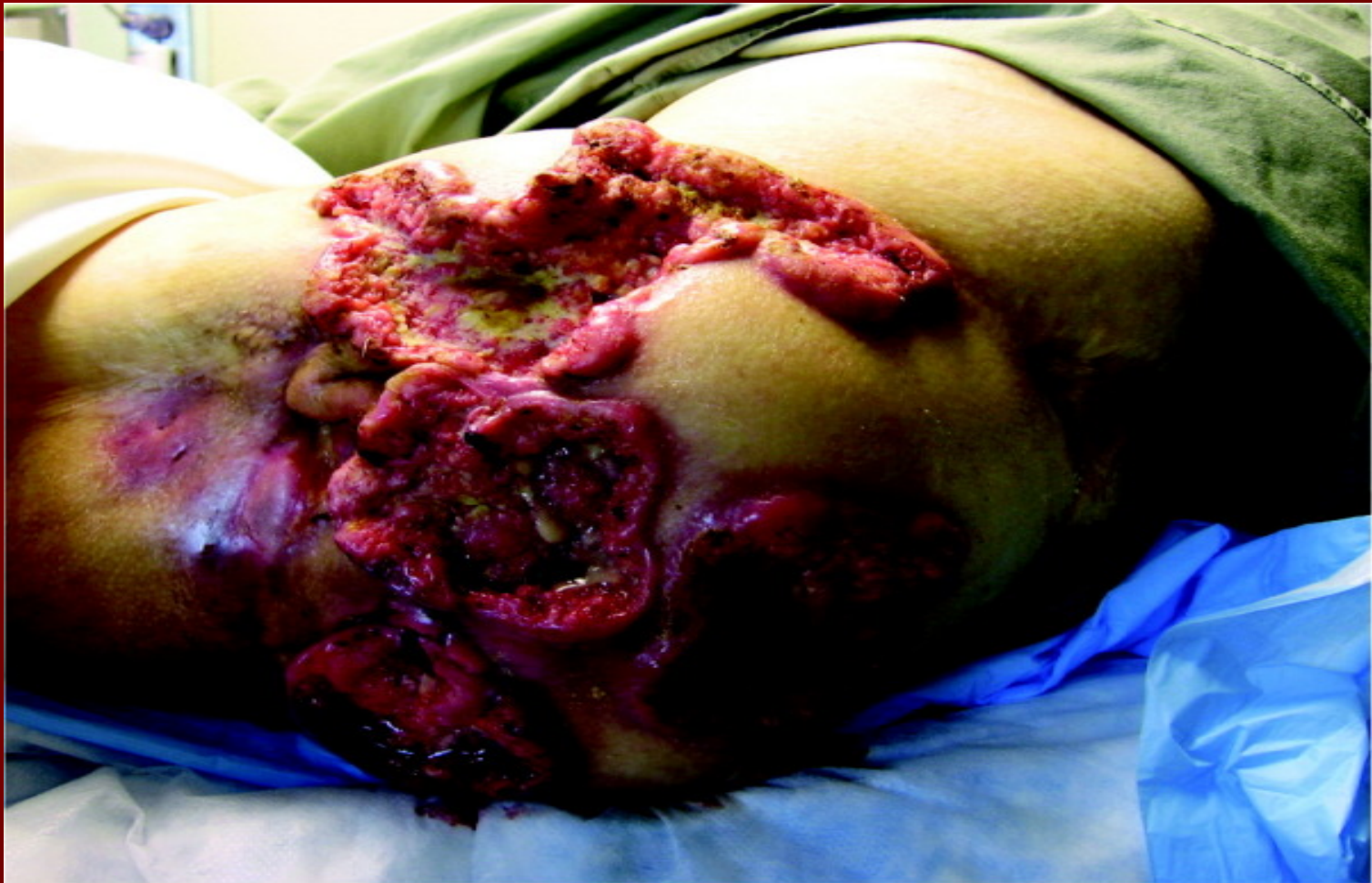

B

Nodular basal cell

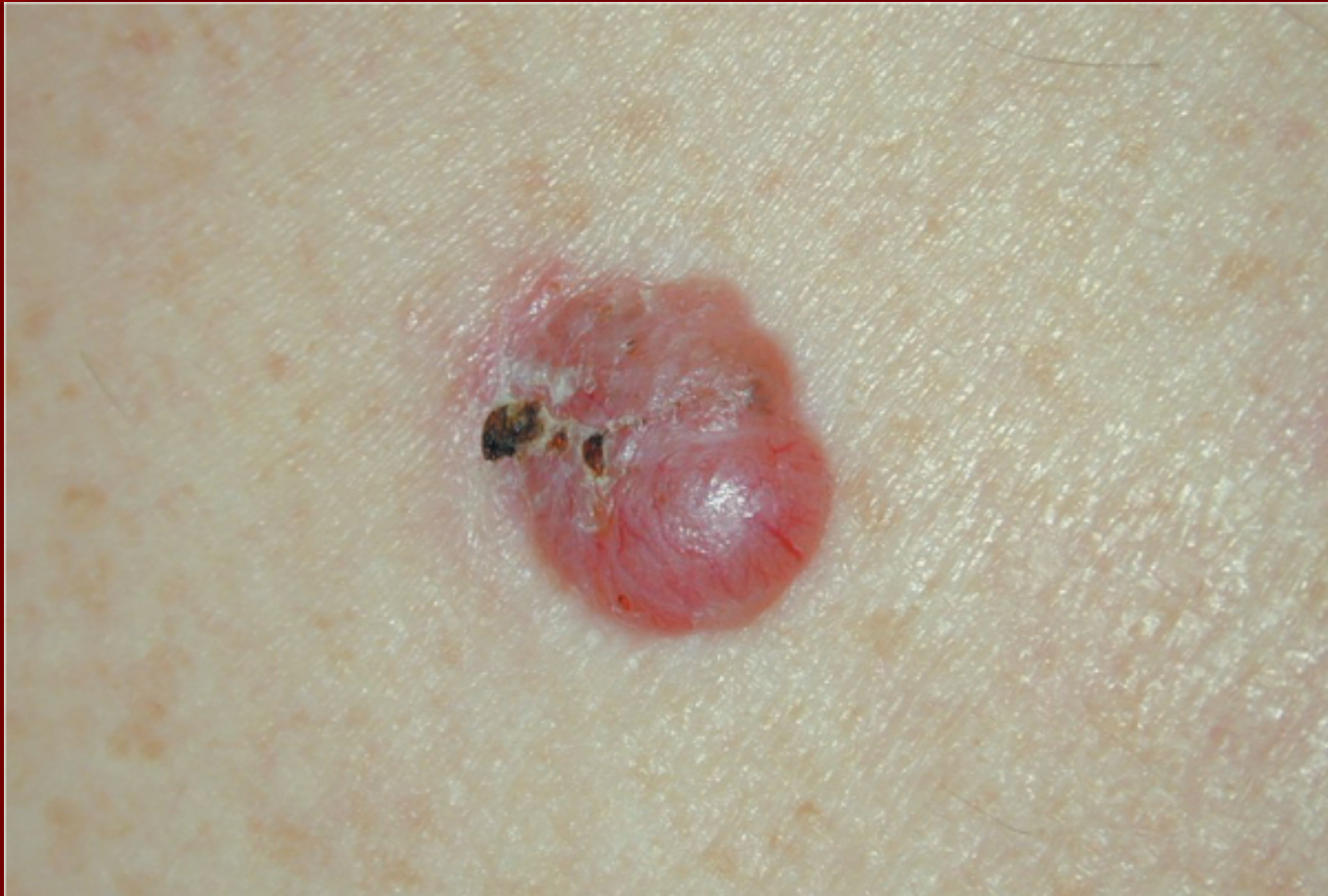

Basal cell



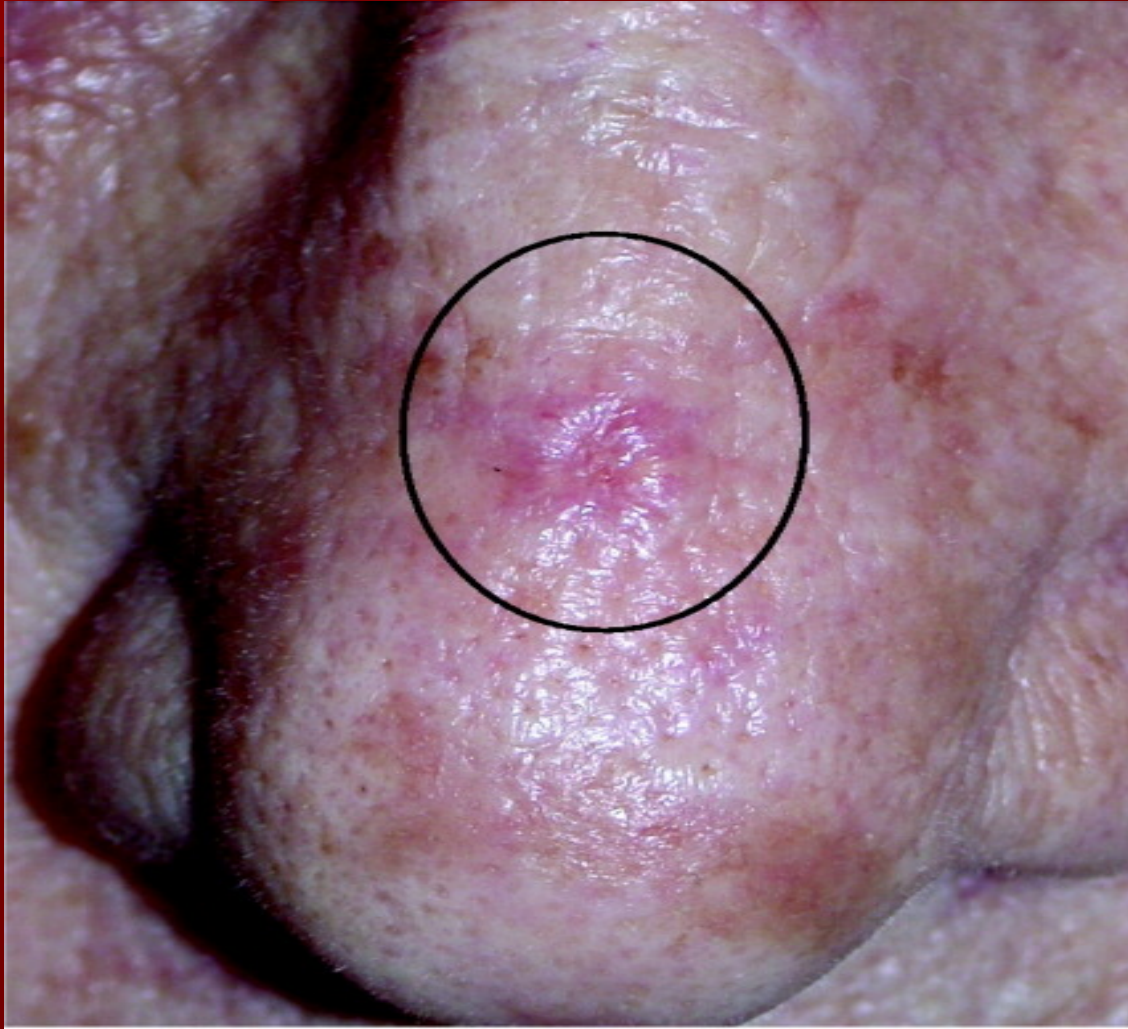

B

Basal cell



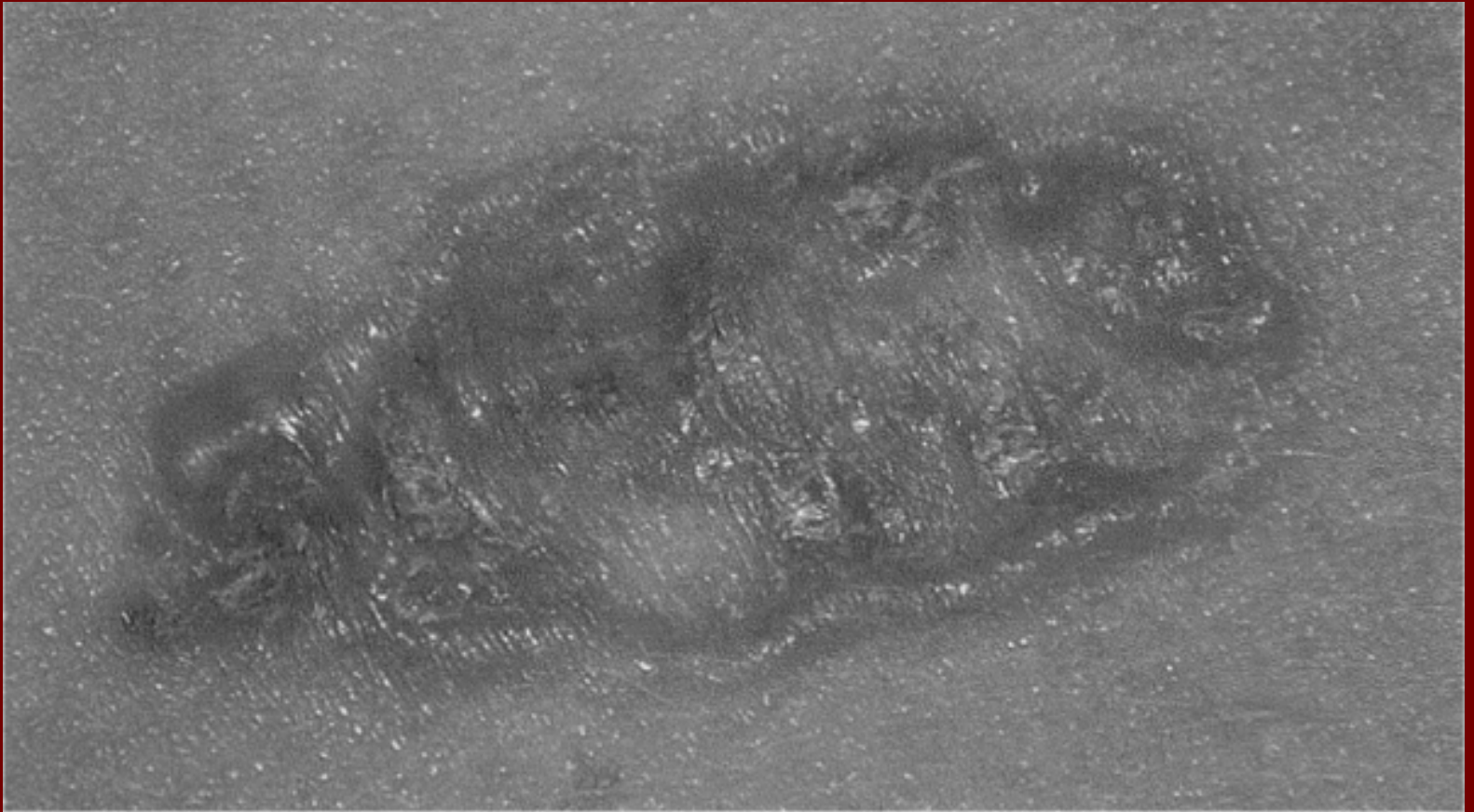

Seborrheic keratosis



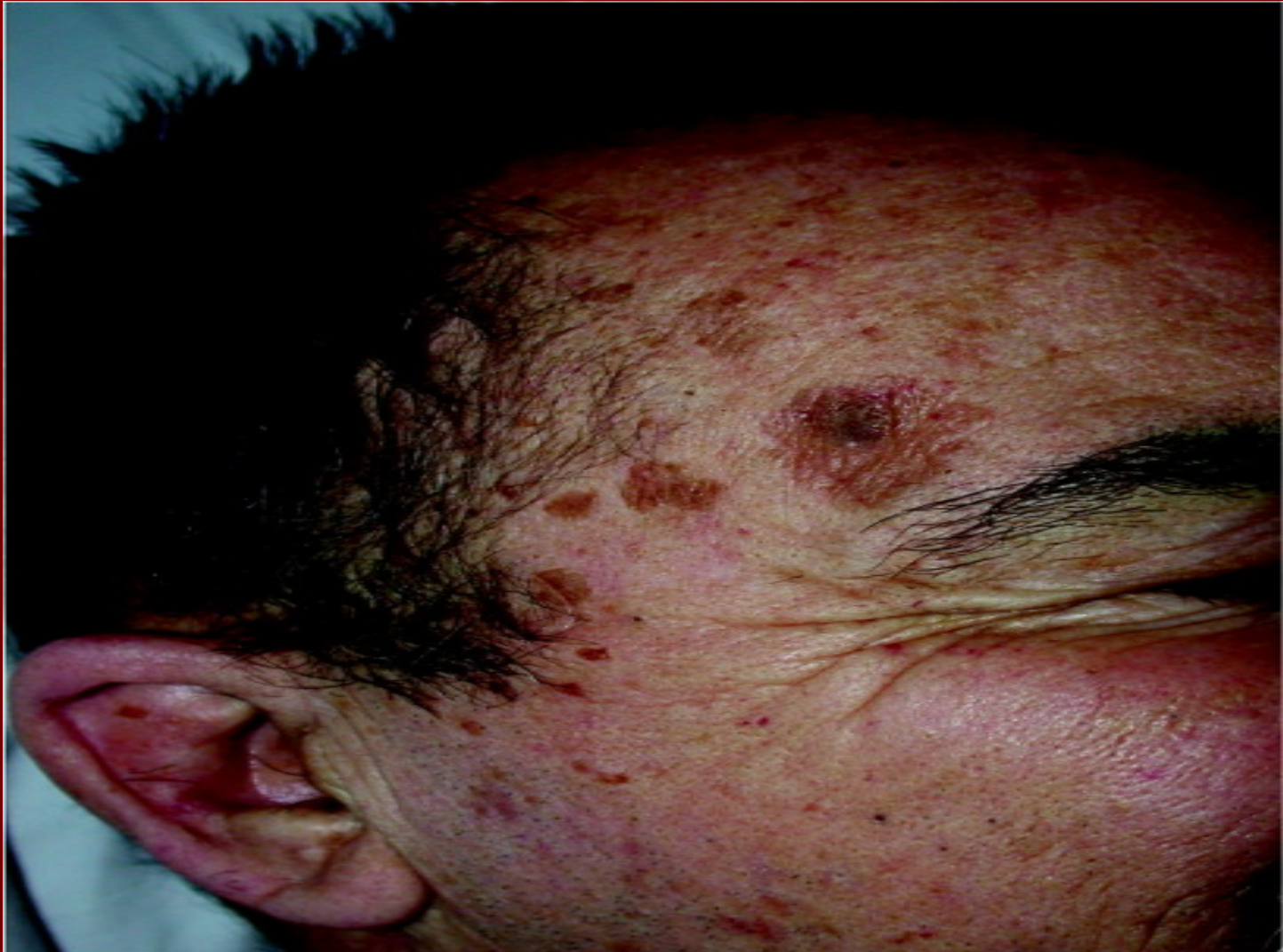

Actinic keratosis



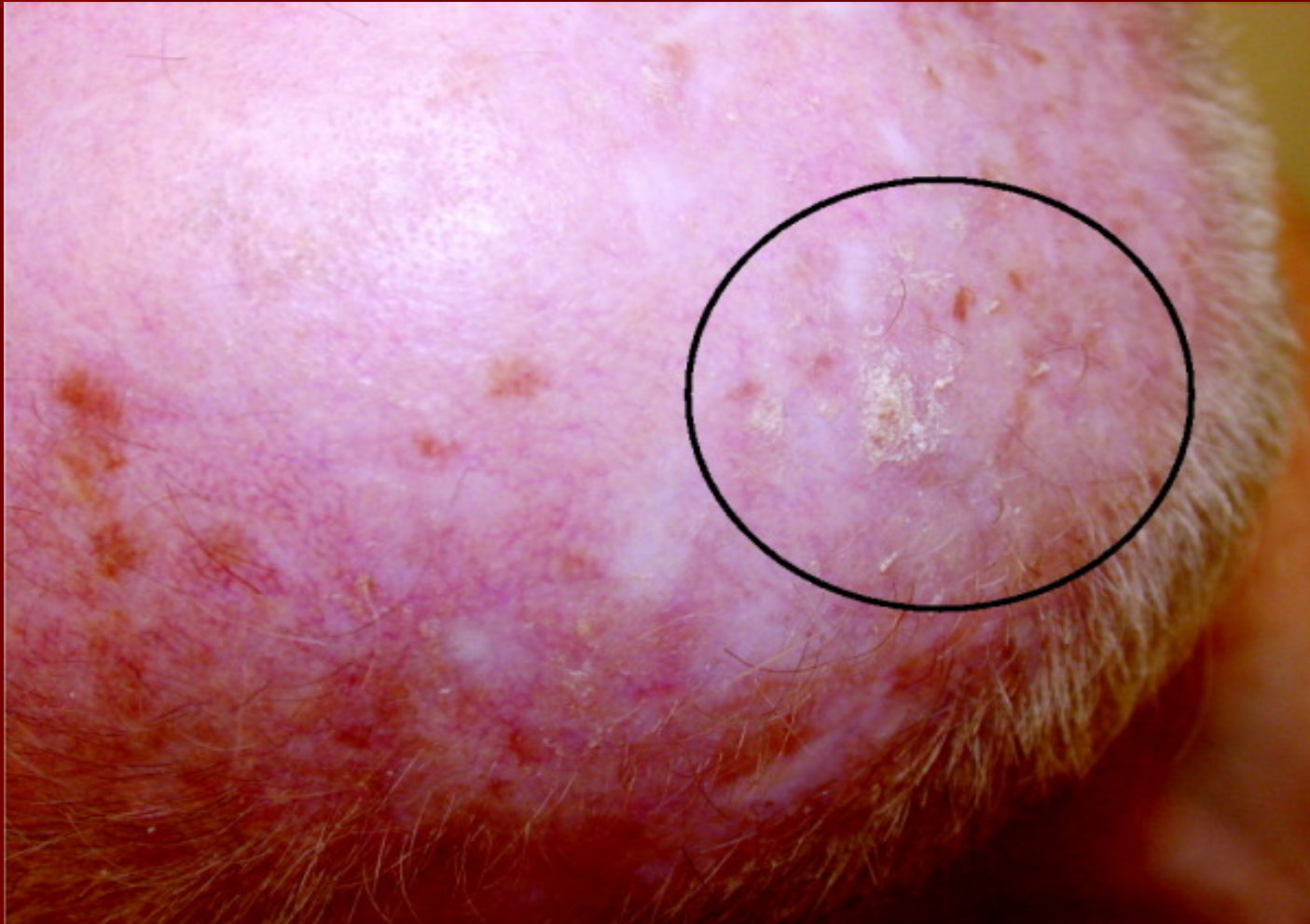

dermatofibromas



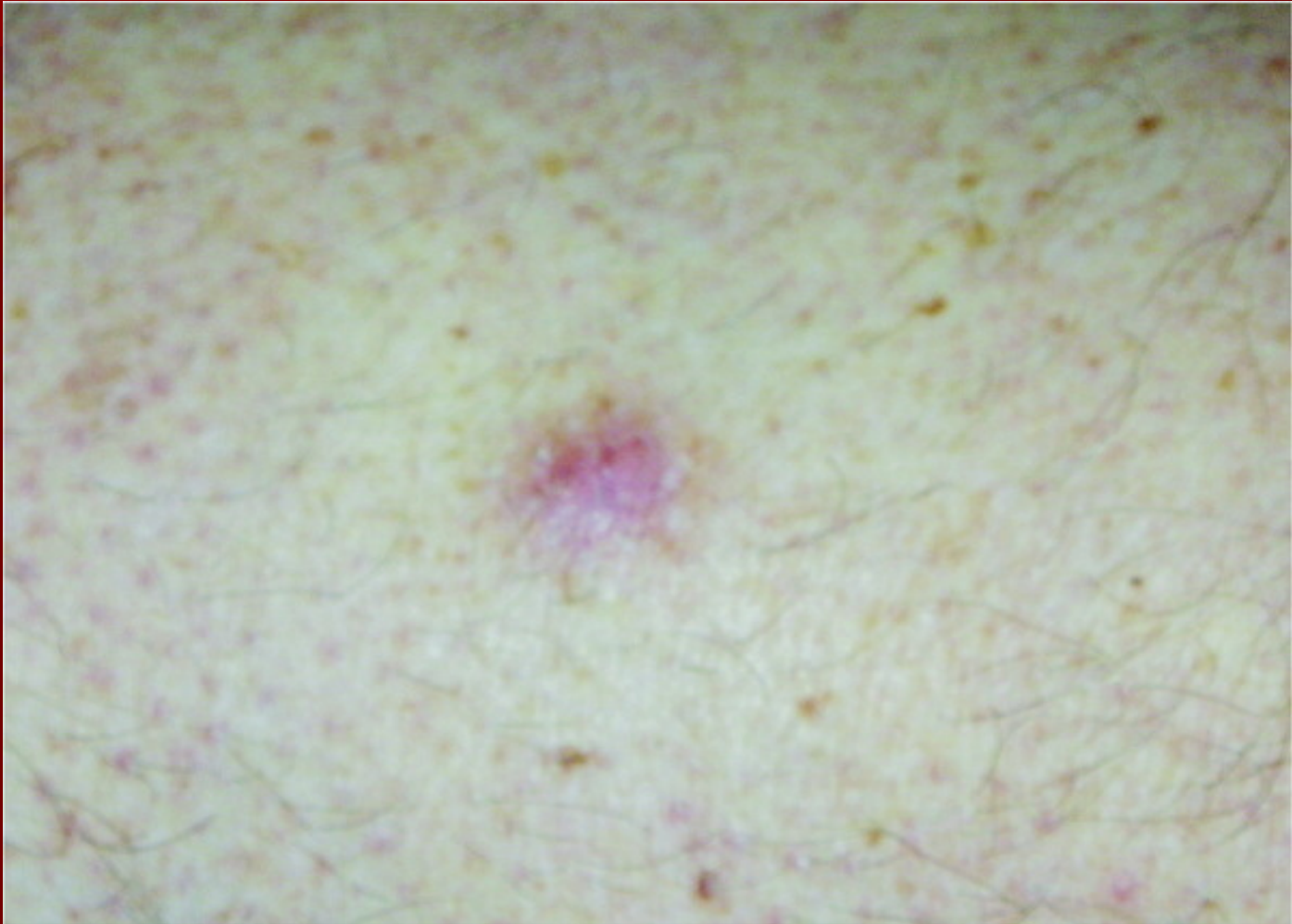

keratoacanthomas



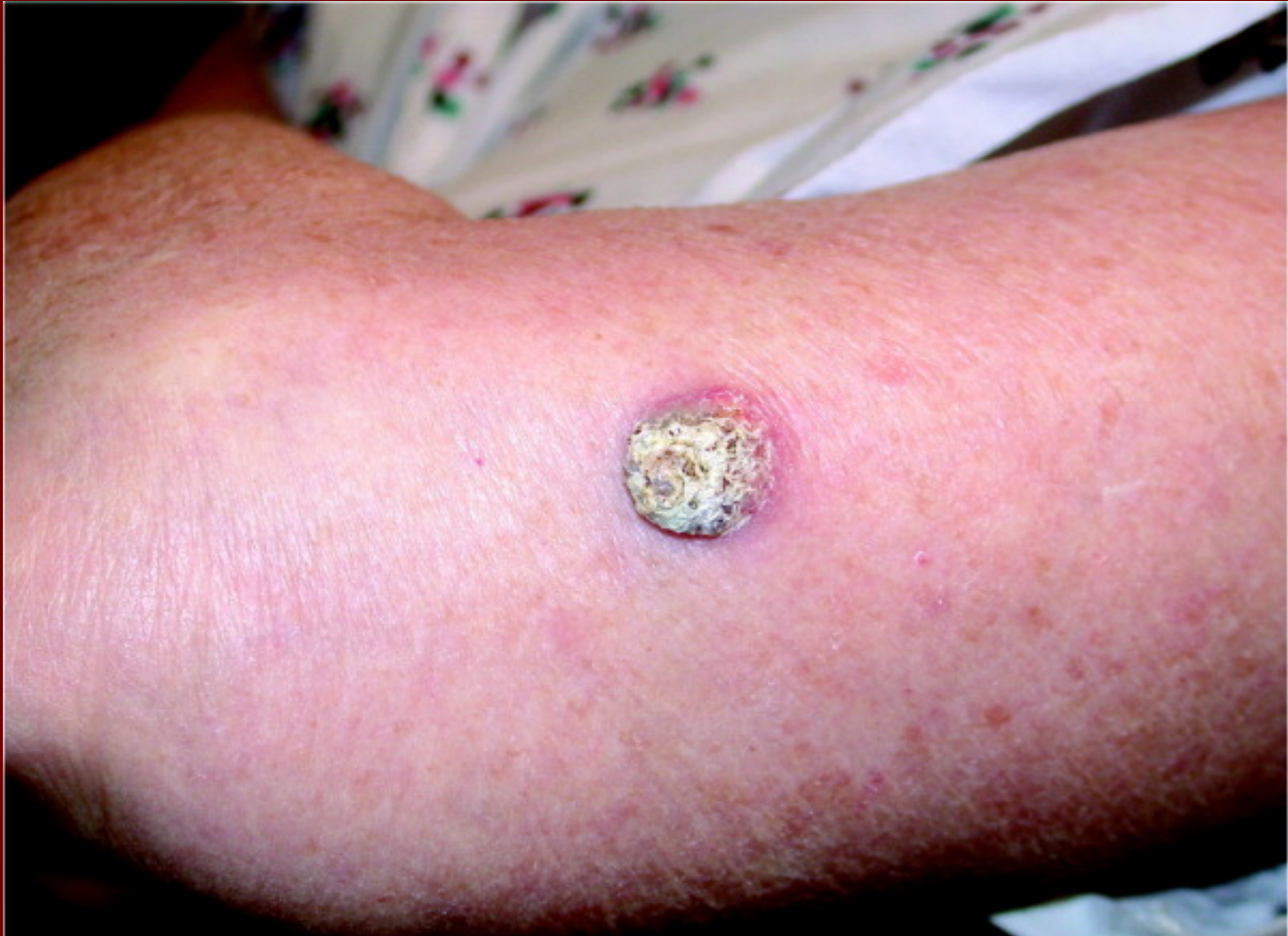

Nevus sebaceous



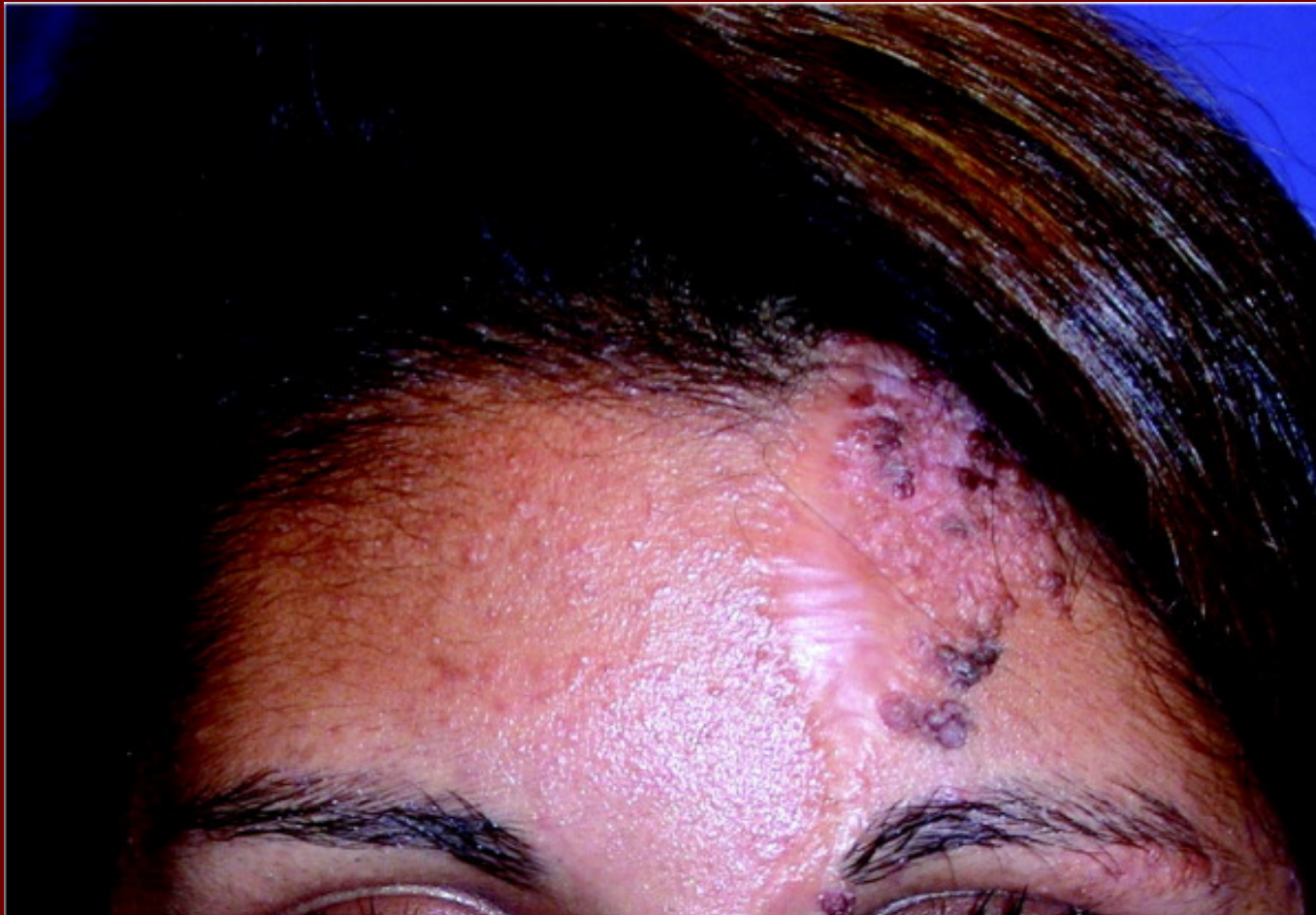

nevus



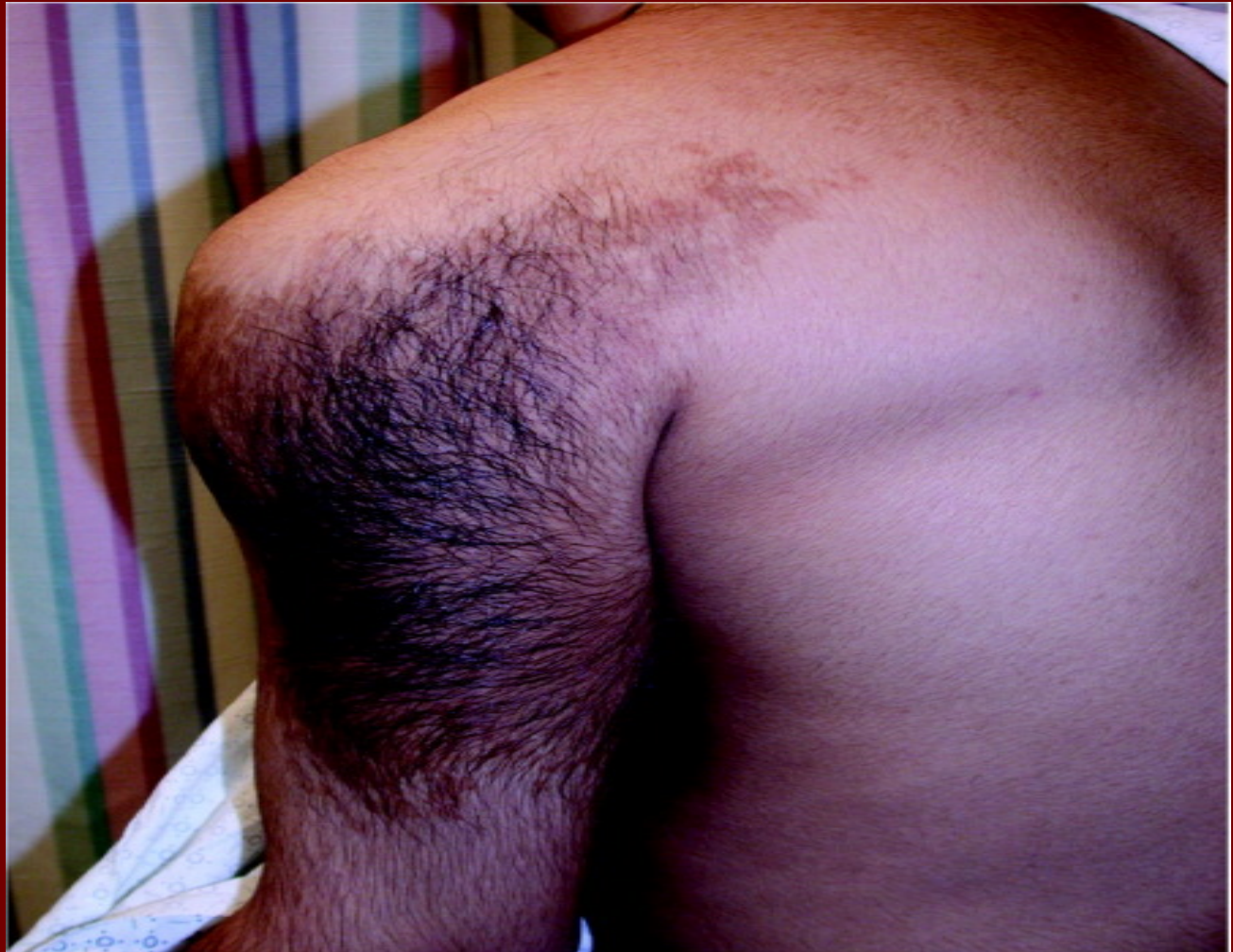

Congenital nevi

